

Cerebellar Glioblastoma Multiforme Presenting as Hypertensive Cerebellar Hemorrhage: Case Report

Goran Lakičević¹ Kenan Arnautović² Dario Mužević³ Thomas Chesney⁴

¹ Department of Neurosurgery, University Hospital, Mostar, Bosnia and Herzegovina

² Semmes-Murphey Clinic, and Department of Neurosurgery, University of Tennessee Health Science Center, Memphis, Tennessee, United States

⁴Pathology Group of Midsouth, Memphis, Tennessee, United States

| Neurol Surg Rep 2014;75:e117-e121.

Address for correspondence Kenan Arnautovic, MD, PhD, Semmes-Murphey Clinic and Department of Neurosurgery, UTHSC, 6325 Humphreys Boulevard, Memphis, TN 38120-2300, United States (e-mail: karnautovic@semmes-murphey.com).

Abstract

Keywords

bleedingcerebellar

hemorrhage

► cerebellum

Background Cerebellar glioblastoma multiforme (GBM) is rare and presents with increased intracranial pressure and cerebellar signs. The recommended treatment is radical resection, if possible, with radiation and chemotherapy.

Clinical Presentation presented with hypertensive cerebellar bleeding and a 2-day history of severe headaches, nausea, vomiting, gait instability, and elevated blood pressure. Computed tomography (CT) showed a left cerebellar hematoma with no obstruction of cerebrospinal fluid and no hydrocephalus. CT angiography showed no signs of pathologic blood vessels in the posterior cranial fossa. The patient was observed in the hospital and discharged. Subsequent CT showed complete hematoma resorption. Two weeks later, he developed headaches, nausea, and worsening cerebellar symptoms. Magnetic resonance imaging (MRI) showed a 4-cm diameter tumor in the left cerebellar hemisphere where the hemorrhage was located. The tumor was radically resected and diagnosed as GBM. The patient underwent radiation and chemotherapy. At a follow-up of 1.5 years, MRIs showed no tumor recurrence.

glioblastoma glioblastoma multiforme
hypertension
hypertensive cerebellar hemory of cerebellar hemory of the first presentation of underlying tumor, specifically GBM. Patients undergoing surgery for cerebellar hemory rhage should have clot specimens sent for histologic examination and have pre- and postcontrast MRIs. Patients not undergoing surgery should have MRIs done after hematoma resolution to rule out underlying tumor.

Background and Importance

Glioblastoma multiforme (GBM) is the most common and malignant astrocytic brain tumor,^{1–6} representing 15 to 20% of all intracranial tumors. They account for about half of all cerebral gliomas.^{3,4,7,8} They most often arise in the cerebral hemispheres with a predilection for the frontal and temporal

received August 30, 2013 accepted March 15, 2014 published online May 28, 2014 DOI http://dx.doi.org/ 10.1055/s-0034-1376198. ISSN 2193-6358. lobes.^{2,7,9,10} The cerebellum is the most infrequent location of GBMs,^{1,3,4,11-13} comprising only a small proportion of all GBM cases found in the brain (0.24–3.4%). Only ~ 180 cases have been reported.^{5,8,10,14-18}

An initial presentation of a cerebellar GBM as a hypertensive cerebellar hemorrhage has not been reported thus far. We present the unique case of a patient who initially presented

© 2014 Georg Thieme Verlag KG Stuttgart · New York



³Department of Neurosurgery, Osijek University School of Medicine, Osijek, Croatia

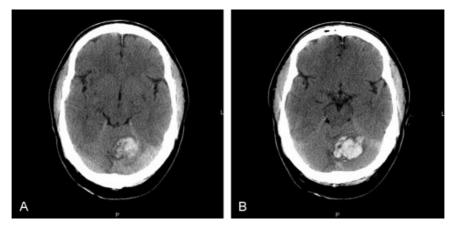

Fig. 1 (A,B) The axial T1-weighted noncontrast computed tomography images at presentation. Note the large hyperdense area in the left cerebellar hemisphere consistent with hypertensive cerebellar hemorrhage.

with a massive hypertensive hemorrhage in the left cerebellar hemisphere. A month after the hematoma resolved, a cerebellar GBM was identified. Details of the clinical picture, radiologic presentation, and surgical and oncologic treatment of this case are described.

Clinical Presentation

A middle-age man with a history of hypertension was admitted to the intensive care unit (ICU) from the emergency department. The patient had a clinical history of generalized headache, gait and trunk instability, and elevated blood pressure. The symptoms had been worsening for 2 days before admission. At the time of presentation, he had been mildly lethargic with a Glasgow Coma Scale score of 14. His neurologic signs included cerebellar ataxia, tandem gait inability, and dysmetria. The patient had a markedly elevated blood pressure of 160/100 mm Hg, but the results of all routine biochemical investigations were normal. A computed tomography (CT) scan without contrast revealed a large hemorrhage in the left cerebellar hemisphere, measuring \sim 4 cm in diameter, but no obstruction of the fourth ventricle or hydrocephalus (**Fig. 1**). CT angiography did not reveal any abnormalities in the blood vessels of the cerebellum (>Fig. 2). The patient remained clinically stable during observation and was treated conservatively. He spent 5 days in the ICU and another 5 days on the neurosurgery hospital service. There were no indications for surgery. During his hospital stay, CT scans were repeated twice and revealed a gradual resorption of blood in the left cerebellar hemisphere.

The patient was discharged with improvement of neurologic deficits, and a follow-up CT scan of the brain showed complete resorption of the hemorrhage 2 weeks after discharge (**-Fig. 3**). At his follow-up appointment 2 weeks later, however, the results of the patient's neurologic examination were worse. He had developed progressively worsening cerebellar signs with gait disturbance, nystagmus, nausea, and clumsiness of the extremities. Magnetic resonance imaging (MRI) studies of the brain revealed a left cerebellar mass (**-Fig. 4**). Subsequently, the patient underwent a posterior fossa craniotomy by the senior author (K.A.) with radical microsurgical resection of the tumor. Microscopic examination of the tissues revealed normal cerebellar tissue and the presence of a neoplasm. The tumor displayed a pattern of cellular organization not normally seen in the cerebellum or cerebrum. Dominant histopathologic features included hypercellularity, nuclear anisonucleosis and hyperchromatism, disorganization, hypervascularity, endothelial proliferation, extensive microcystic changes, and "malignant" giant cells. The tumor cells stained uniformly positive for gliofibrillary acid protein and neuron specific enolase, and they did not have the reticulin stain pattern of a cerebellar hemangioblastoma (**– Fig. 5**).

Postoperatively, the patient developed hydrocephalus and was treated with a third ventriculostomy. He recovered well and his cerebellar signs eventually resolved. He then underwent radiotherapy with concomitant and adjuvant temozolomide beginning 24 days after surgery. Irradiation was delivered in a 54-Gy dose divided into 27 fractions. An MRI study of the brain with and without contrast 6 days after surgery confirmed radical tumor removal. The MRI was

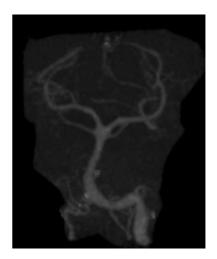

Fig. 2 Computed tomography angiography of the posterior cranial circulation. No abnormal blood vessels were seen.

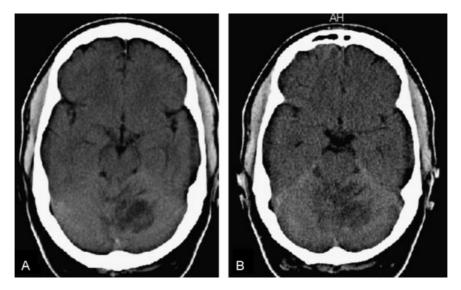

Fig. 3 (A, B) Axial noncontrast computed tomography scan 2 weeks after hemorrhage. Note the hypodense area in the left cerebellar hemisphere showing the hematoma resorption.

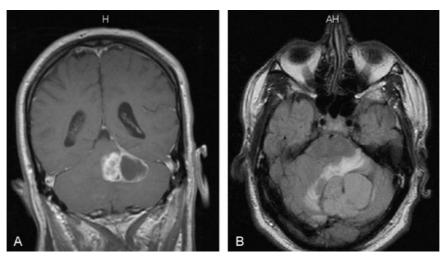

Fig. 4 (A) Coronal T1-weighted postcontrast magnetic resonance imaging (MRI) and (B) axial flair MRI. Note the left cerebellar mass lesion with cystic areas. There is nonhomogeneous tumor enhancement (A) and some perilesional edema (B).

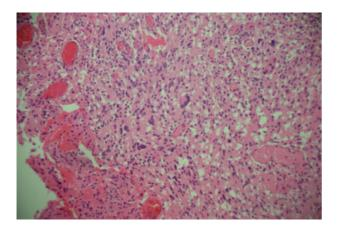

Fig. 5 The hypercellular cerebellar specimen reveals disorganized architecture with multiple giant hyperchromatic nuclei including several malignant multinucleate giant cells, extensive microcystic change, and vascular endothelial proliferation consistent with glioblastoma multiforme (hematoxylin and eosin stain; original magnification ×400).

repeated every 3 months since and -1.5 years later—no evidence of tumor recurrence has been found (**\succ Fig. 6**).

Discussion

GBM is the most common primary intracranial tumor in adults.^{2,4,9,19,20} Approximately two-thirds of the cases occur in adult patients, with a peak incidence around the sixth decade and a second peak in the first decade.^{9,16,21–23} The male-to-female ratio is 2:1.^{3,19,24} The main characteristic of GBM is a diffuse and infiltrative growth that follows white-matter pathways, even through the corpus callosum.^{4,16} The prognosis for patients with GBM remains poor despite multi-modality treatment involving surgery, radiotherapy, and chemotherapy.^{6,16,21,25}

Cerebellar GBMs

The scarcity of cerebellar GBMs is unexplained.^{1,3,25} One would anticipate these tumors to arise in the cerebellar

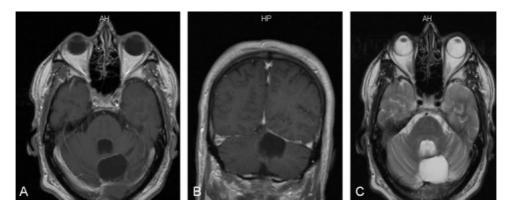

Fig. 6 (A) Axial and (B) coronal T1-weighted postcontrast magnetic resonance imaging (MRI). (C) T2-weighted axial MRI taken after surgery. Note the radical tumor removal in the left cerebellar hemisphere.

location at a rate of $\sim 10\%$ because the weight of the cerebellum is 10% of the weight of the whole brain.^{12,22,24} Cerebellar GBMs spread quickly and have a poor prognosis. Adults with an infratentorial GBM have a median overall life expectancy of \sim 10 months, with a 1-year life expectancy of 38%. 5,8,11,12,16 In children, the prognosis is also poor, with a mean survival time of 10 months.⁶ Primary cerebellar GBMs are exceedingly rare in childhood, with only \sim 20 cases having been reported.^{3,6,7,12,26} The diagnosis of a GBM of the cerebellum is not usually suspected preoperatively, but certain features on CT and MRI studies may indicate a GBM.^{8,9,19,21} Cerebellar metastasis and anaplastic astrocytoma are the common differential diagnoses in adults.^{5,7,19,23} Ependymomas, or even extra-axial tumors such as vestibular schwannomas, may also be in the differential diagnosis.^{2,11,25} Surgical resection or stereotactic biopsy is essential to confirm the diagnosis.18,21,22

Like other glial lesions, cerebellar GBMs do not present in any specific way. The pattern of presentation depends on the site of the tumor and its speed of spread to the posterior fossa.^{11,13,14} Patients often have headaches, signs of increased intracranial pressure, and cerebellar signs including cerebellar ataxia, an inability to perform a tandem gait, dysmetria, and dysdiadochokinesia.^{3,8,10–14,16} The duration of symptoms before presentation varies from 1 to 4 months, a period significantly shorter than that of the more common tumors of the posterior fossa, which tend to have a longer history before presentation.^{9,23,25,26}

GBMs of the cerebellum may also occur and present in atypical ways.^{4,18,27} One case reported in the literature describes the development of a cerebellar GBM after surgery for a medulloblastoma.²⁶ Radiation therapy as a contributory or causative factor of GBM has also been suggested, and one cerebellar GBM occurred after irradiation of a cerebellar astrocytoma.²⁷ One case report describes a cerebellar GBM in a patient diagnosed earlier with neurofibromatosis type I.²

Hypertensive Cerebellar Hemorrhage and GBM

Long-standing hypertension with degenerative changes in the vessel walls and subsequent rupture is believed to be the most common cause of a typical cerebellar hemorrhage.^{10,13,28} Blood dyscrasias, amyloid angiopathy, arteriovenous malfor-

mations, trauma, and sympathomimetic abuse are less common causes of cerebellar hemorrhage. Cerebellar hemorrhages have been reported to be rare in patients after supratentorial or spinal surgery and in patients with spontaneous intracranial hypotension.^{18,29,30} The location of the hemorrhage is important in determining the symptoms and clinical course, and the location may be more important than the absolute hematoma size for prognosis.^{13,30,31} Generally speaking, the more lateral the hemorrhage and the smaller the hematoma, the more likely the brainstem structures are spared and the better the prognosis. Brainstem damage by compression from an expanding mass in the posterior fossa is a common and feared complication.^{18,28,30}

Suprasellar GBMs have a known propensity for bleeding.^{11,32} Furthermore, as noted earlier, cerebellar hypertensive hemorrhage is frequently encountered in neurosurgical practice. In our review of the English-language literature, however, we were unable to find a hypertensive cerebellar hemorrhage as the presenting entity of a GBM. Based on our experience, hypertensive cerebellar hemorrhage may disguise an underlying cerebellar GBM, and awareness of this possibility may avoid delay in diagnostics and treatment.

Based on their clinical and neuroradiologic presentations, cerebellar hypertensive hematomas are treated surgically (external ventricular drainage to resolve hydrocephalus, surgical removal of a blood clot, or both) or with observation and repeated CT scans until blood resorption is documented. Careful control of blood pressure with medication titration is recommended.^{10,18,28,30}

Conclusion

A cerebellar GBM is a very rare clinical entity. Hypertensive cerebellar hemorrhage may be the first presentation of an underlying tumor, specifically a GBM. Based on our experience with this patient, we recommend that patients who undergo surgery for a cerebellar hypertensive hemorrhage should have the removed blood clots sent for careful histologic examination to rule out the possibility of an underlying tumor (including GBM). They should then be followed with pre and postcontrast MRI studies. Patients with cerebellar bleeding who are followed conservatively and do not undergo surgical removal of the blood clot should have a pre- and postcontrast MRI study done immediately after the hematoma resolves to prevent any potential delay in diagnosis and treatment.

Acknowledgment

The authors wish to thank Andrew J. Gienapp for technical and copy editing, preparation of the manuscript and figures, and publication assistance with this manuscript.

Financial Disclosure

The authors have no sources of financial support to disclose.

References

- Aun RA, Stavale JN, Silva Junior D. Glioblastoma multiforme of the cerebellum. Report of a case. [in Portuguese]. Arq Neuropsiquiatr 1981;39(3):350–354
- 2 Broekman ML, Risselada R, Engelen-Lee J, Spliet WG, Verweij BH. Glioblastoma multiforme in the posterior cranial fossa in a patient with neurofibromatosis type I. Case Rep Med 2009;2009:757898
- 3 Gusnard DA. Cerebellar neoplasms in children. Semin Roentgenol 1990;25(3):263–278
- 4 Lai PH, Ho JT, Chen WL, et al. Brain abscess and necrotic brain tumor: discrimination with proton MR spectroscopy and diffusion-weighted imaging. AJNR Am J Neuroradiol 2002;23(8): 1369–1377
- 5 Miller EM, Mani RL, Townsend JJ. Cerebellar glioblastoma multiforme in an adult. Surg Neurol 1976;5(6):341–343
- 6 Pombo R, Tortelly-Costa A, Bulacio E, Hahn MD, de Carvalho ML. Cerebellar glioblastoma multiforme: report of a case in a child. [in Portuguese]. Arq Neuropsiquiatr 1985;43(1):102–107
- 7 Ushio Y, Arita N, Yoshimine T, Ikeda T, Mogami H. Malignant recurrence of childhood cerebellar astrocytoma: case report. Neurosurgery 1987;21(2):251–255
- 8 Zito JL, Siva A, Smith TW, Leeds M, Davidson R. Glioblastoma of the cerebellum. Computed tomographic and pathologic considerations. Surg Neurol 1983;19(4):373–378
- 9 Law M, Cha S, Knopp EA, Johnson G, Arnett J, Litt AW. High-grade gliomas and solitary metastases: differentiation by using perfusion and proton spectroscopic MR imaging. Radiology 2002; 222(3):715–721
- 10 Mirsen T. Acute treatment of hypertensive intracerebral hemorrhage. Curr Treat Options Neurol 2010;12(6):504–517
- 11 Inamasu J, Kuramae T, Nakatsukasa M. Glioblastoma masquerading as a hypertensive putaminal hemorrhage: a diagnostic pitfall. Neurol Med Chir (Tokyo) 2009;49(9):427–429
- 12 Kulkarni AV, Becker LE, Jay V, Armstrong DC, Drake JM. Primary cerebellar glioblastomas multiforme in children. Report of four cases. J Neurosurg 1999;90(3):546–550

- 13 Kurita M, Endo M, Kitahara T, Fujii K. Subarachnoid haemorrhage due to a lateral spinal artery aneurysm misdiagnosed as a posterior inferior cerebellar artery aneurysm: case report and literature review. Acta Neurochir (Wien) 2009;151(2):165–169
- 14 Rosenfeld J, Rossi ML, Briggs M. Glioblastoma multiforme of the cerebellum in an elderly man. A case report. Tumori 1989;75(6): 626–629
- 15 Tsung AJ, Prabhu SS, Lei X, Chern JJ, Benjamin Bekele N, Shonka NA. Cerebellar glioblastoma: a retrospective review of 21 patients at a single institution. J Neurooncol 2011;105(3):555–562
- 16 Vertosick FT Jr, Selker RG. Brain stem and spinal metastases of supratentorial glioblastoma multiforme: a clinical series. Neurosurgery 1990;27(4):516–521; discussion 521–512
- 17 Weber DC, Miller RC, Villà S, et al. Outcome and prognostic factors in cerebellar glioblastoma multiforme in adults: a retrospective study from the Rare Cancer Network. Int J Radiat Oncol Biol Phys 2006;66(1):179–186
- 18 Zafar A, Khan FS. Clinical and radiological features of intracerebral haemorrhage in hypertensive patients. J Pak Med Assoc 2008; 58(7):356–358
- 19 Bilaniuk LT. Adult infratentorial tumors. Semin Roentgenol 1990; 25(2):155–173
- 20 Demir MK, Hakan T, Akinci O, Berkman Z. Primary cerebellar glioblastoma multiforme. Diagn Interv Radiol 2005;11(2): 83–86
- 21 Kopelson G. Cerebellar glioblastoma. Cancer 1982;50(2):308-311
- 22 Kuroiwa T, Numaguchi Y, Rothman MI, et al. Posterior fossa glioblastoma multiforme: MR findings. AJNR Am J Neuroradiol 1995;16(3):583–589
- 23 Occhiogrosso M, Spada A, Merlicco G, Vailati G, De Benedictis G. Malignant cerebellar astrocytoma. Report of five cases. J Neurosurg Sci 1985;29(1):43–50
- 24 Luccarelli G. Glioblastoma multiforme of the cerebellum: description of three cases. Acta Neurochir (Wien) 1980;53(1-2):107–116
- 25 Hegedüs K, Molnár P. Primary cerebellar glioblastoma multiforme with an unusually long survival. Case report. J Neurosurg 1983; 58(4):589–592
- 26 Schmidbauer M, Budka H, Bruckner R, Vorkapic P. Glioblastoma developing at the site of a cerebellar medulloblastoma treated 6 years earlier. Case report. J Neurosurg 1987;67(6):915–918
- 27 Wisoff HS, Llena JF. Glioblastoma multiforme of the cerebellum five decades after irradiation of a cerebellar tumor. J Neurooncol 1989;7(4):339–344
- 28 Wu YT, Hsieh MF, Chu HY, Lu SC, Chang ST, Li TY. Recurrent cerebellar hemorrhage: case report and review of the literature. Cerebellum 2010;9(3):259–263
- 29 Jao T, Liu HM, Tang SC, Jeng JS. Dissection of the posterior inferior cerebellar artery in a young adult with cerebellar infarct. Acta Neurol Taiwan 2008;17(4):243–247
- 30 Lekic T, Tang J, Zhang JH. Rat model of intracerebellar hemorrhage. Acta neurochirurgica Suppl 2008;105:131–134
- 31 Asato R, Okumura R, Konishi J. "Fogging effect" in MR of cerebral infarct. J Comput Assist Tomogr 1991;15(1):160–162
- 32 Kim YJ, Lee SK, Cho MK, Kim YJ. Intraventricular glioblastoma multiforme with previous history of intracerebral hemorrhage: a case report. J Korean Neurosurg Soc 2008;44(6):405–408